Infections broncho-pulmonaires
chez les patients immunodéprimés :
rôle capital de la TDM thoracique
dans le diagnostic et l'orientation
étiologique

Pneumocystose pulmonaire



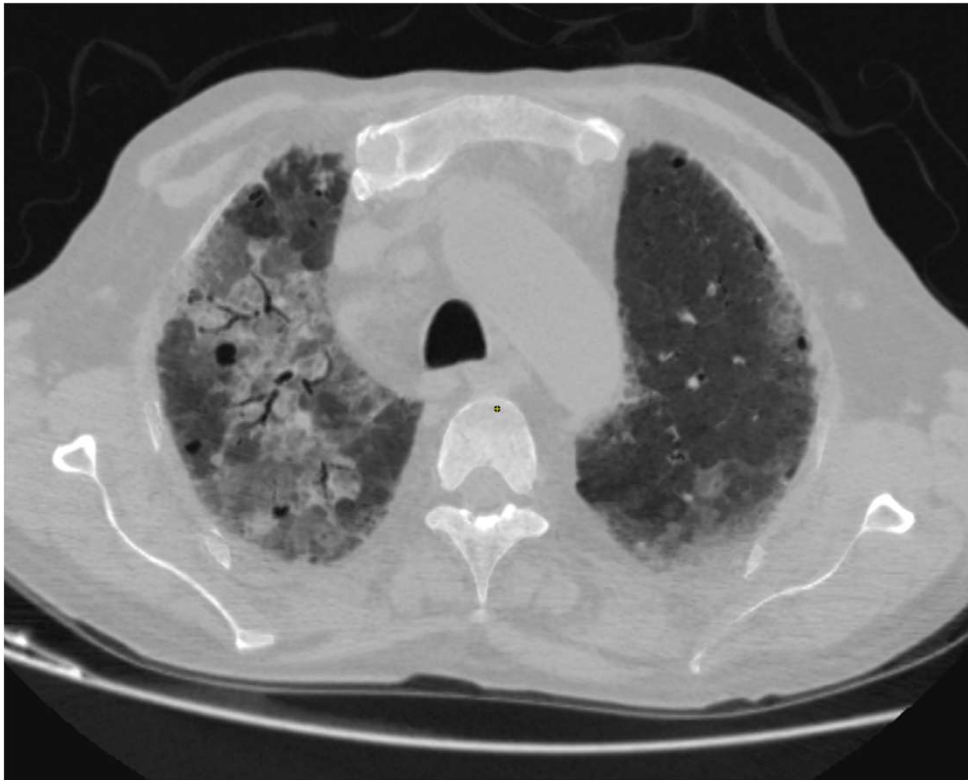

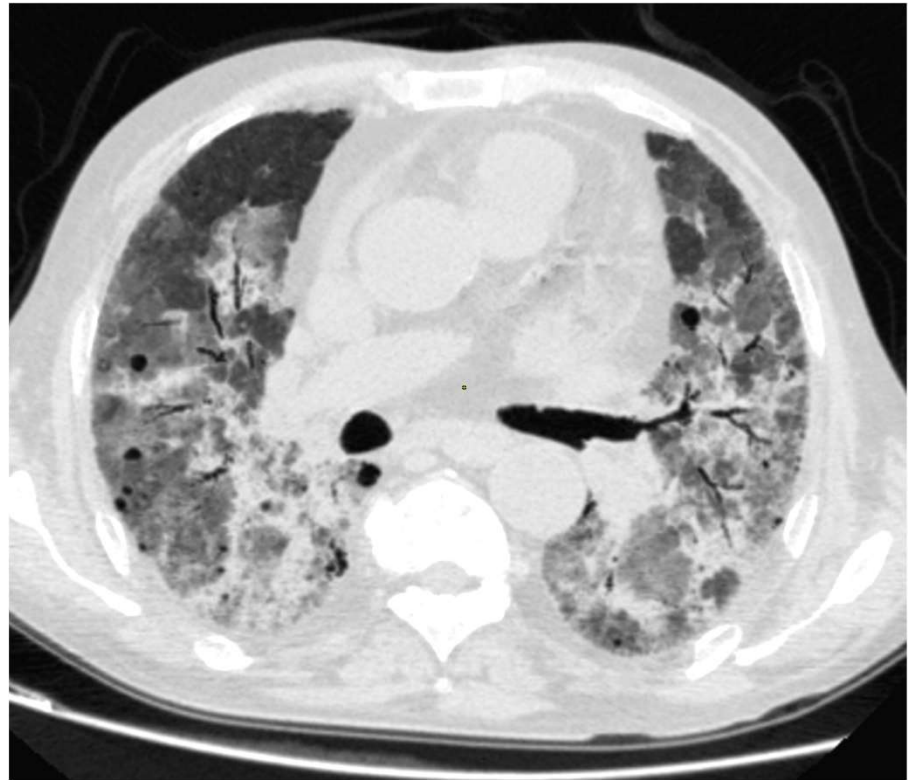

Pneumocystose pulmonaire



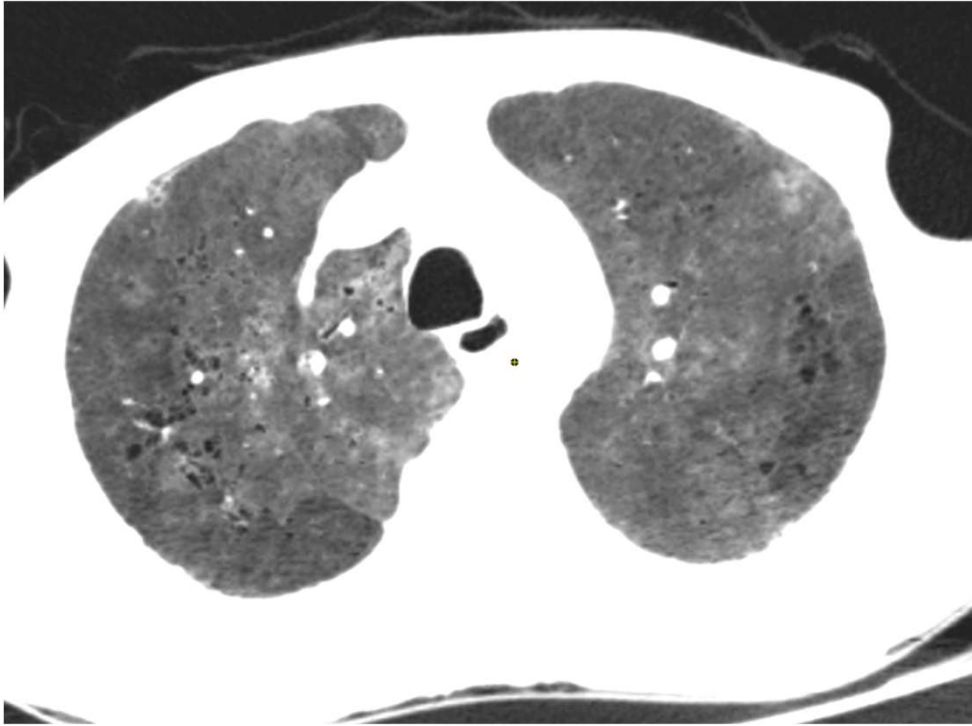

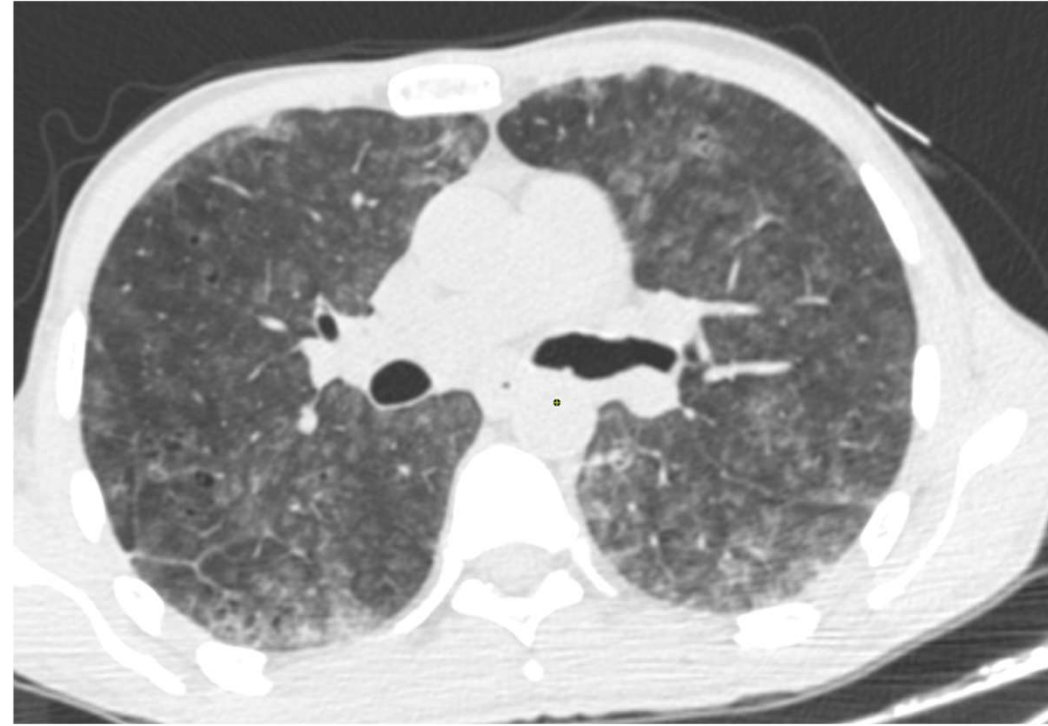

Aspergillose angio-invasive



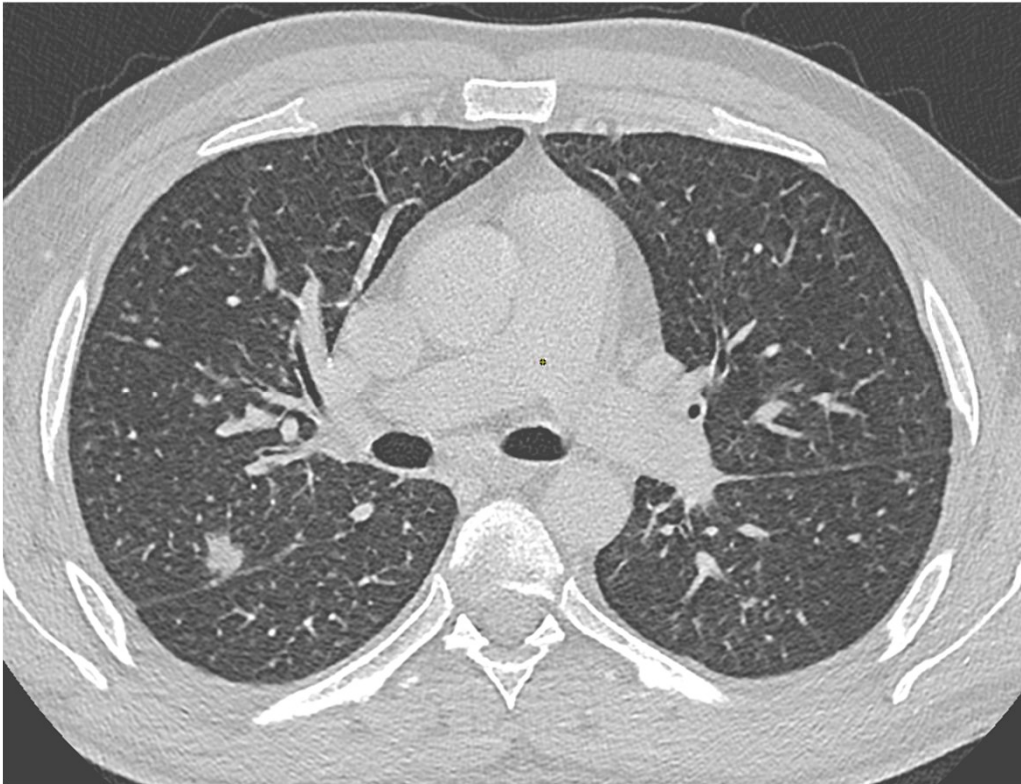

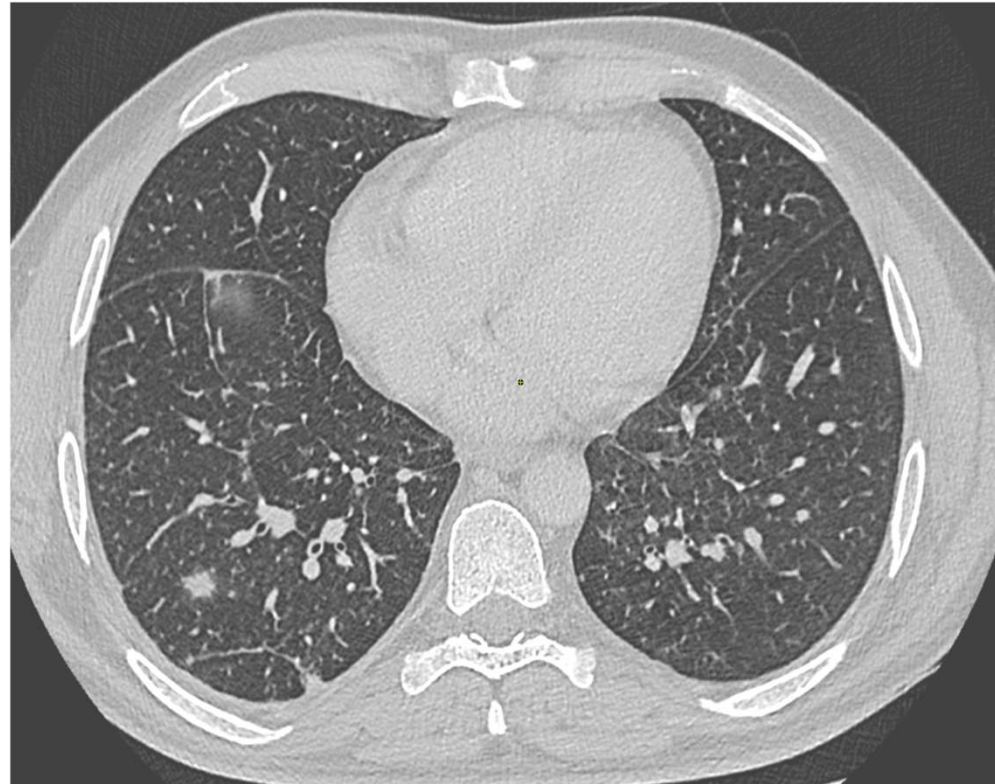

Pneumopathie à VZV

