LYMPHOME B FOLLICULAIRE DE BAS GRADE



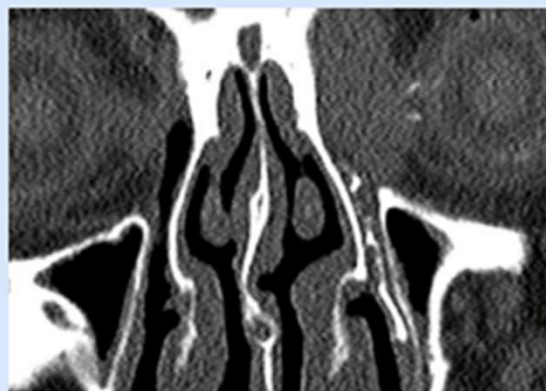

DacryoTDM



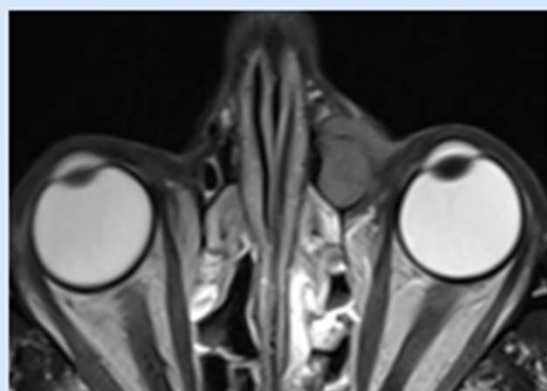

Axial T2 Spin Echo



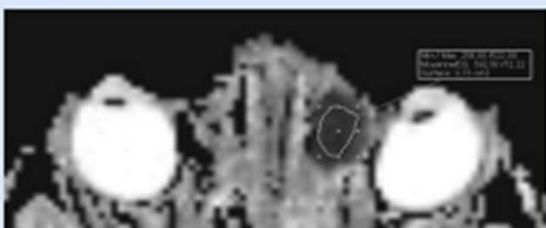

Cartographie ADC



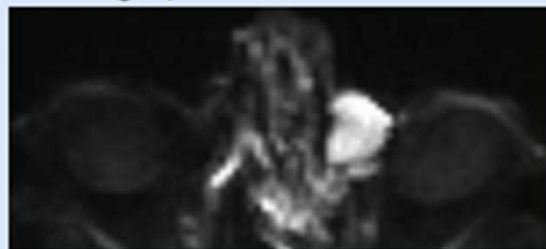

Diffusion (b1000)

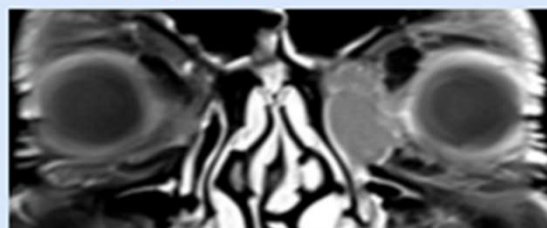

Coronal T1 FS IV+

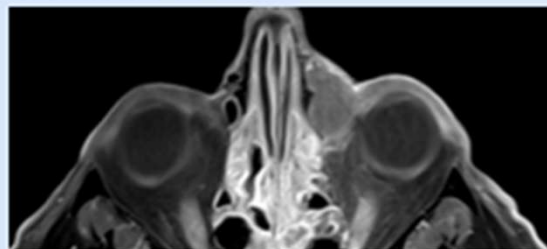

Axial T1 FS IV+

CARCINOME EPIDERMOIDE P16 FAIBLE DIFFERENTIATION



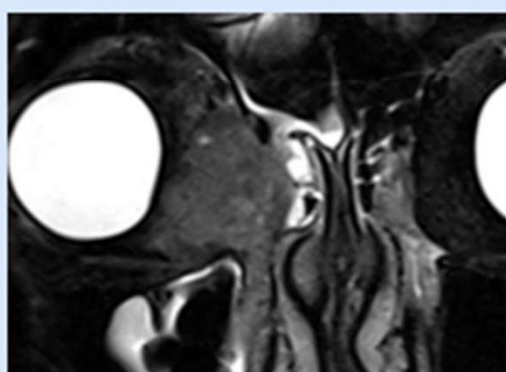

Coronal T2 STIR



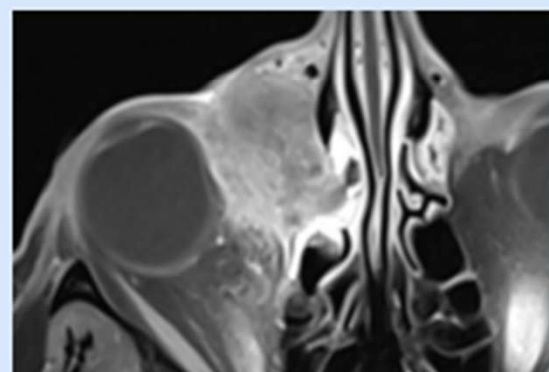

Axial T1 FS IV+



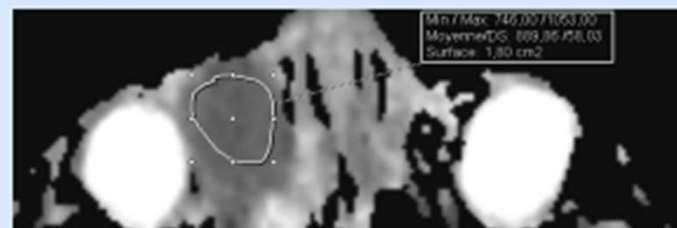

Cartographie ADC



Diffusion (b1000)



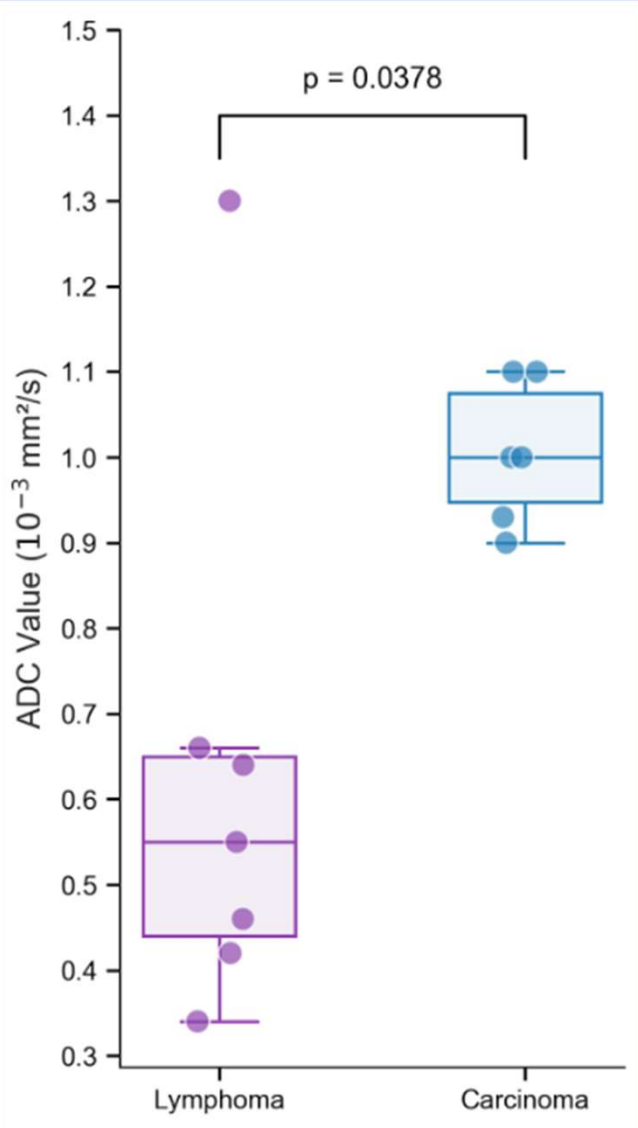

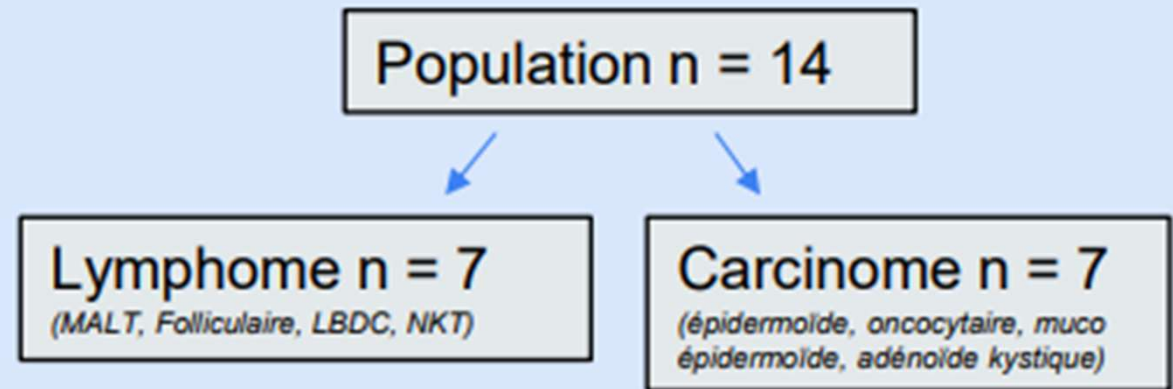

Variable	Test	p-value
mrGado_signal	Fisher Exact	0.0210
mrGado_intensity	Chi-square	0.0325
mrADC_value	Mann-Whitney	0.0378