ETAGE ORBITAIRE

Topographie lésionnelle



10 Patients



10/29

29 Patients

ETAGE ORBITAIRE



Topographie lésionnelle



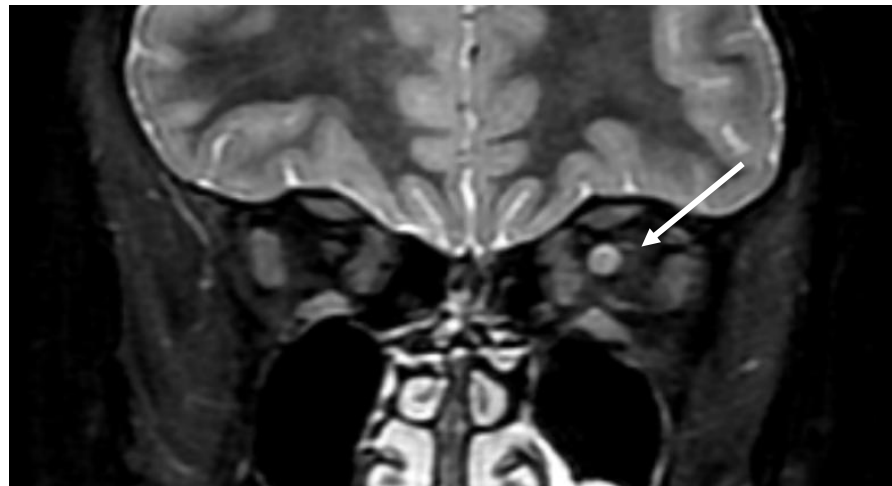

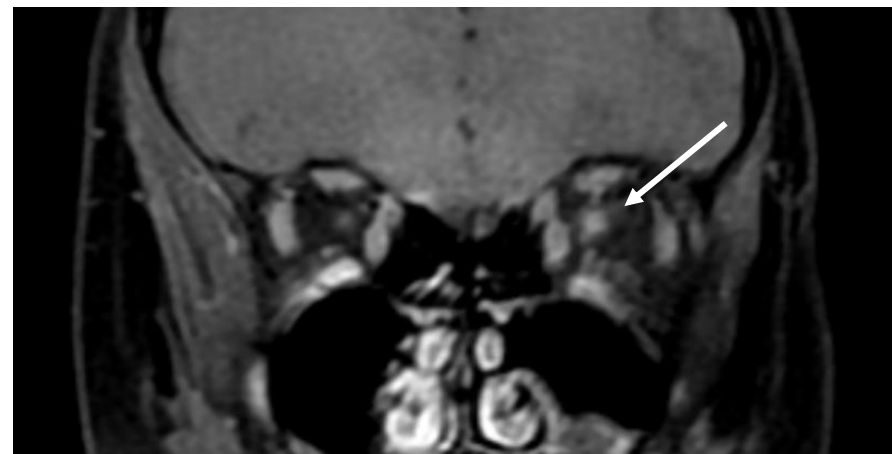

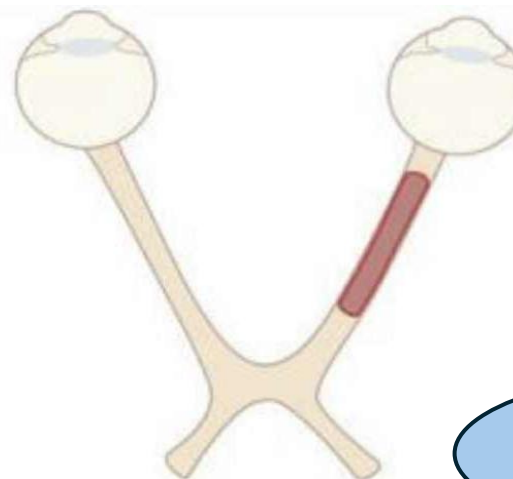

Optic neuritis as an early sign of multiple sclerosis



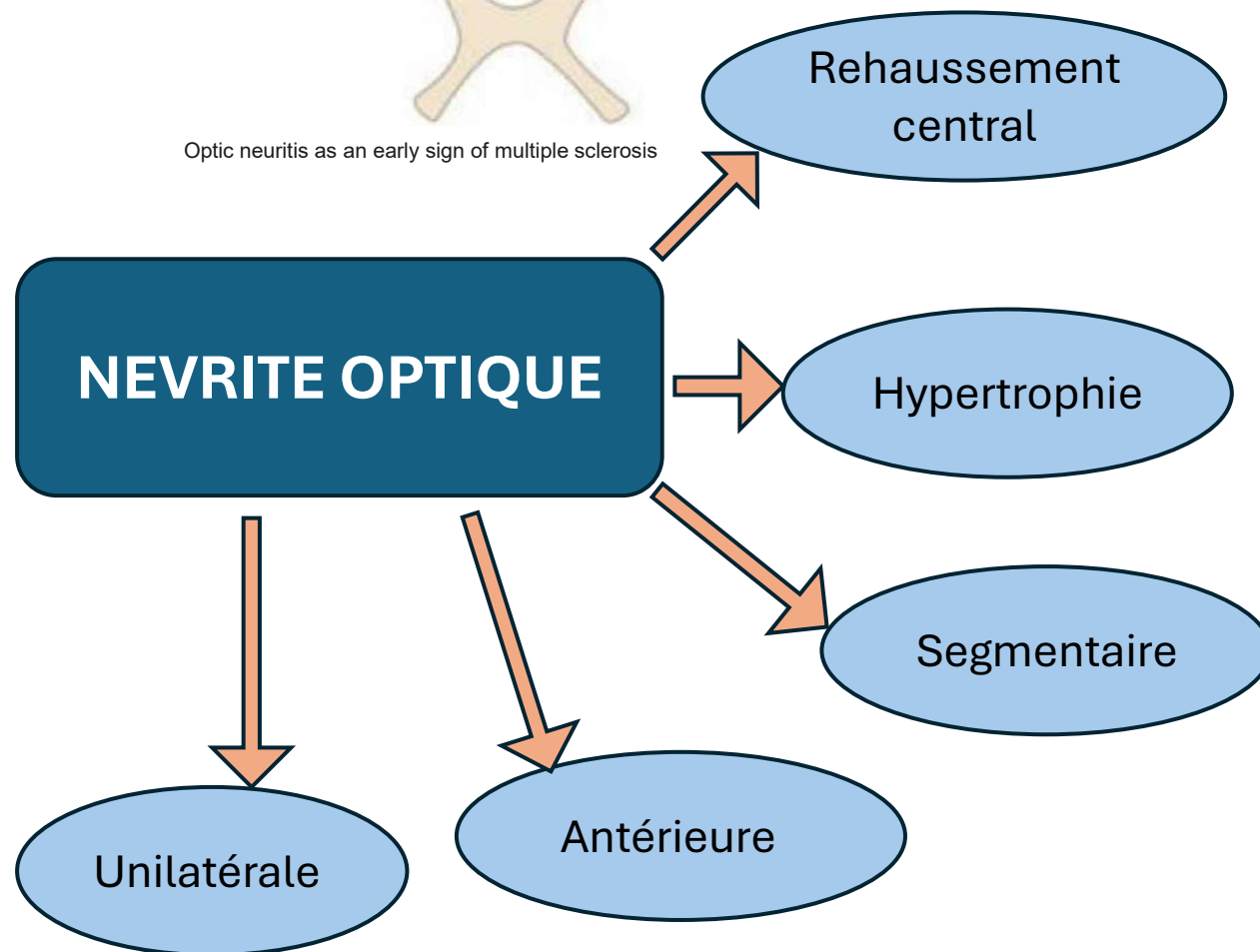

Corrélations radio-électrophysiologiques de l'atteinte du nerf optique



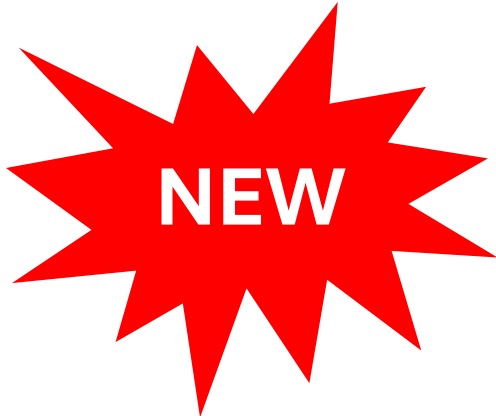

5^{ème} localisation de la DIS

	Anomalie IRM du nerf optique		P
	Fréquence (n)	Pourcentage (%)	
PEV/OCT	10	24.4	0.018

